



Digital Model

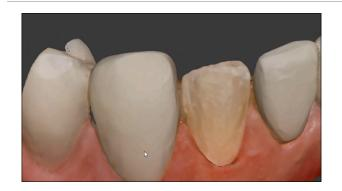

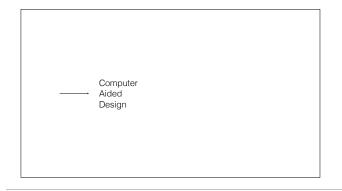



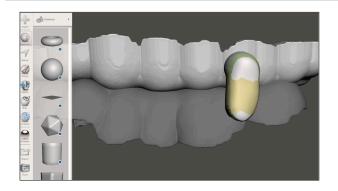

—— Nesting

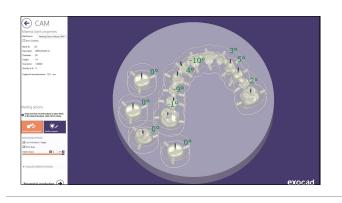



---- Manufacturing









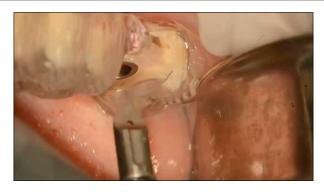

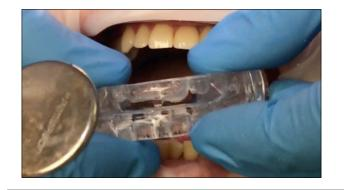

Digital	Models
Digital	IVIOGOIS

Scan Impressions

Scan Models

Scan Intra-Oral

Scan Impressions

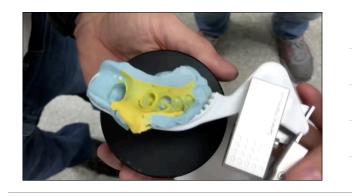

Scan Model



Scan Intra-Oral

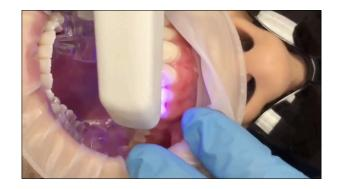

CT Scan Impressions

CT Scan Stone Models

CT Scan Patient

CT Scan Impressions

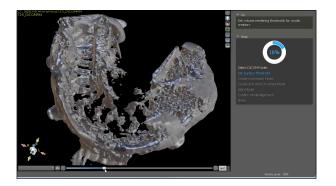

CT Scan Stone Models

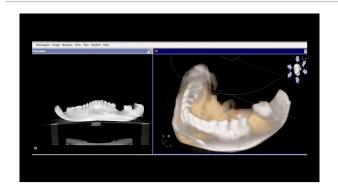

CT Scan Patient

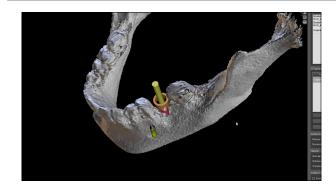

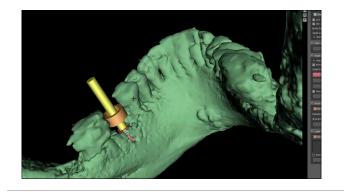

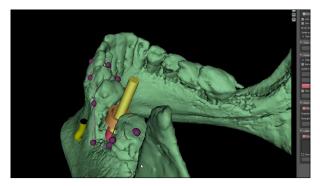

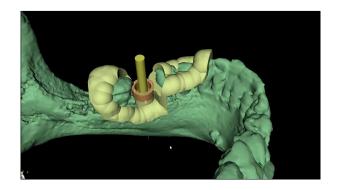





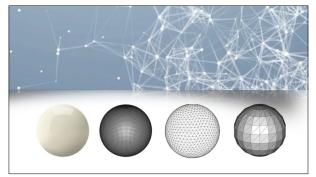

STL vs. PLY vs. OBJ





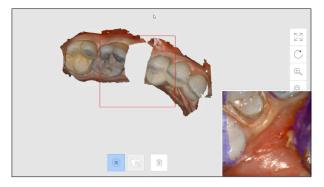

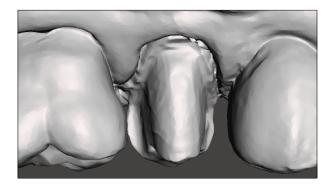

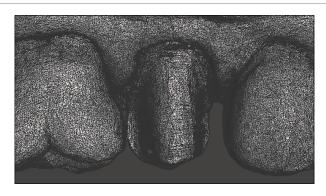

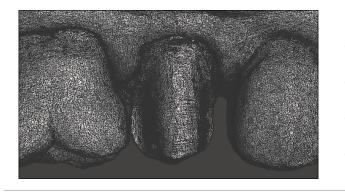

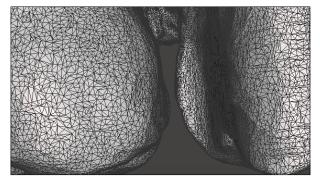





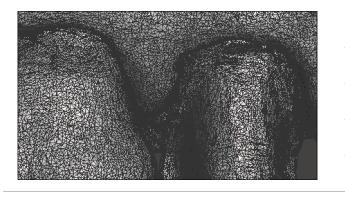





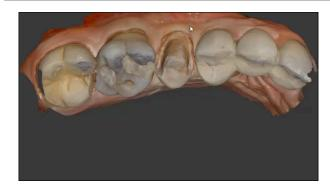

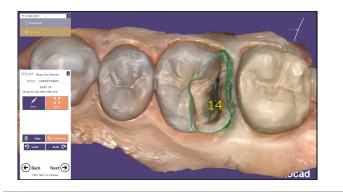

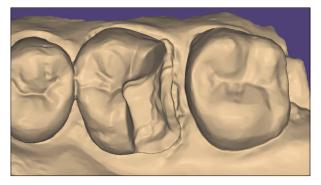

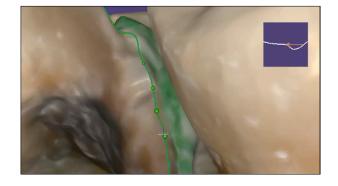

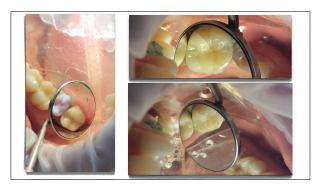

Normal Mode vs. High Resolution Mode

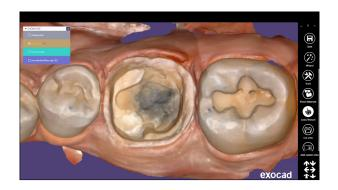



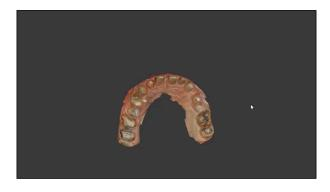

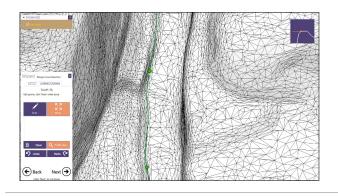

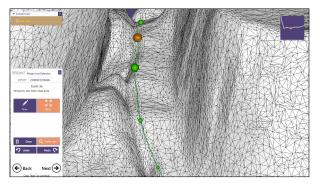

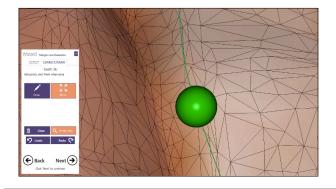

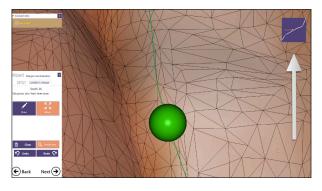

Building Models

Additive and Editable

Independent of Sequence and Time

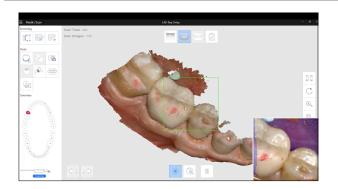

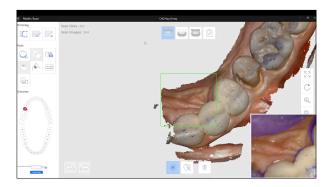

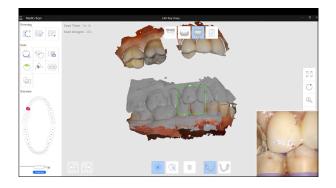

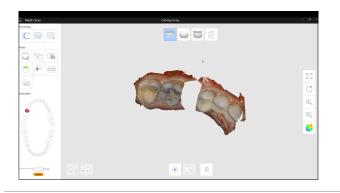

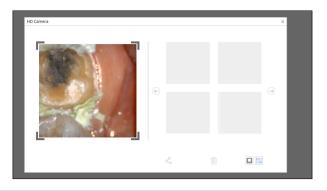

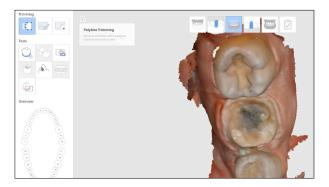

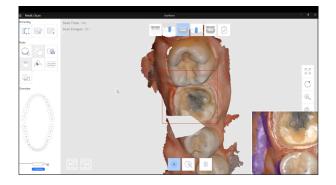



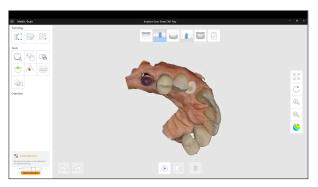

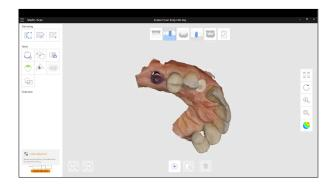

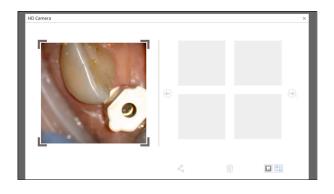



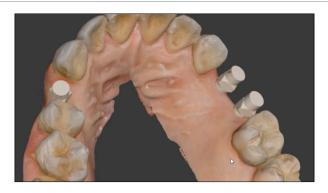

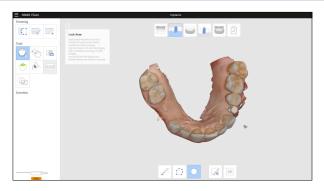

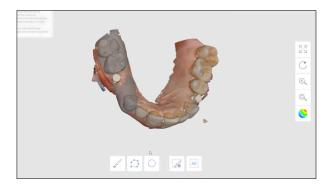

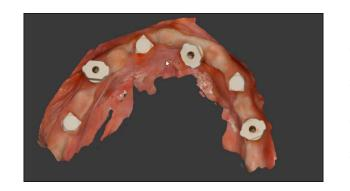

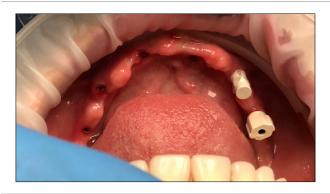

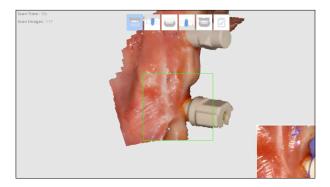

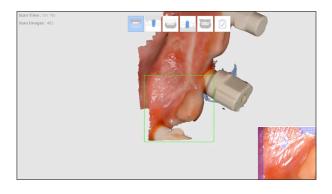

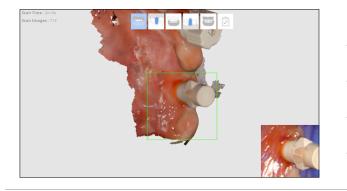

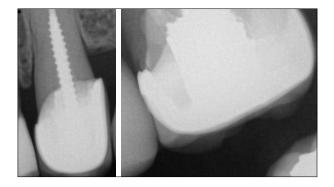

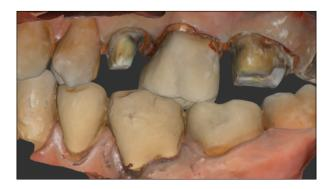

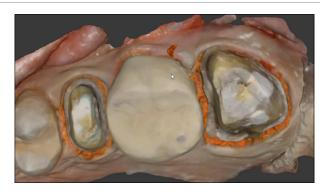

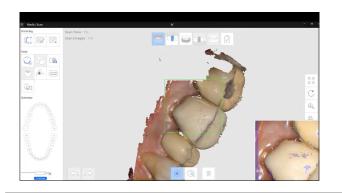

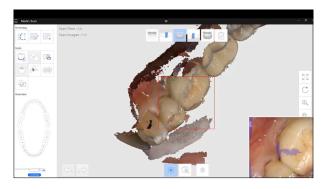

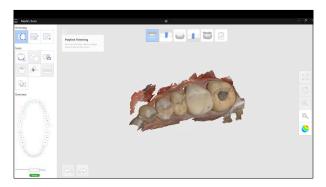

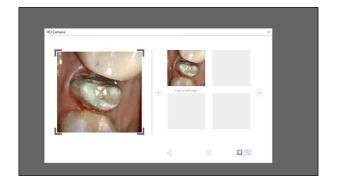



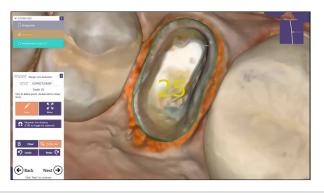

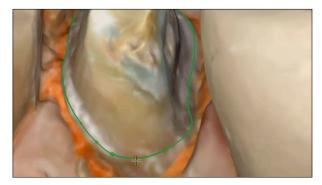

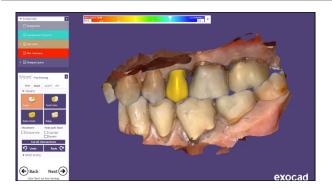



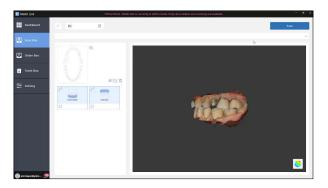

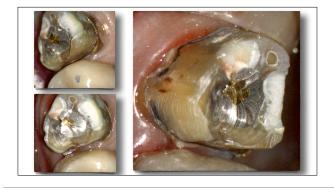

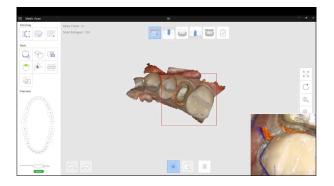

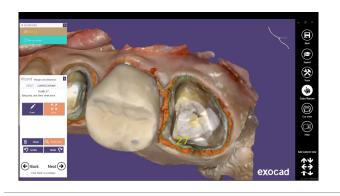

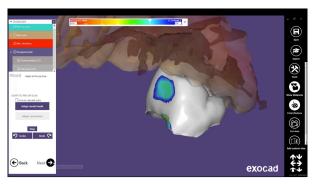

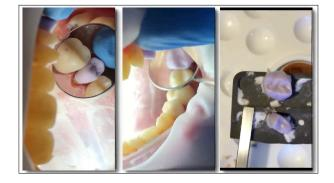

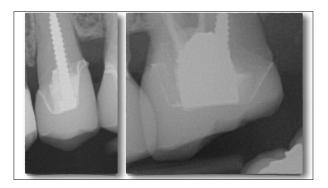

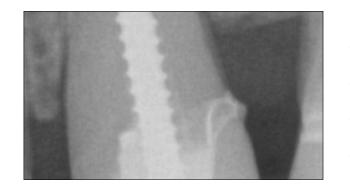

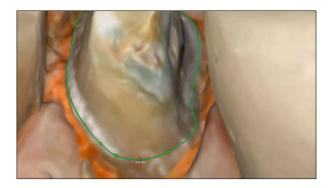

Errors in Models

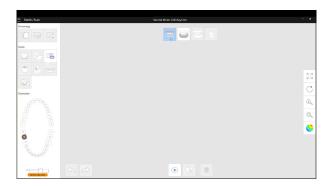



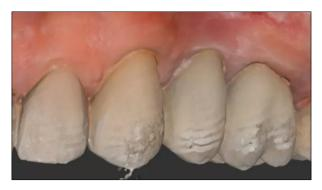

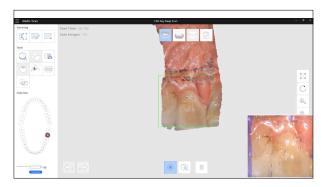

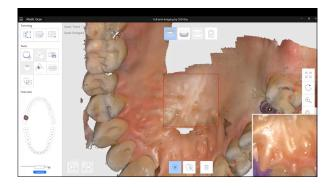

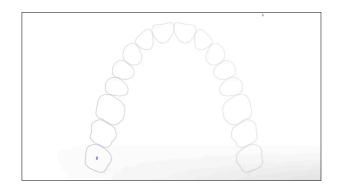

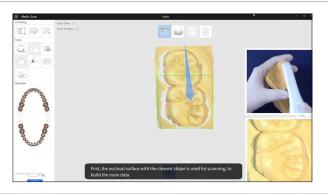

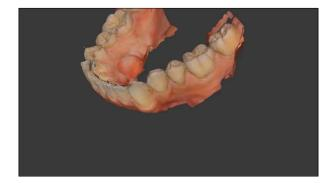

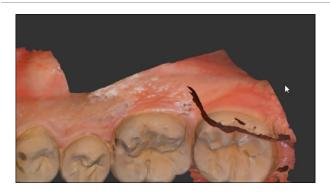

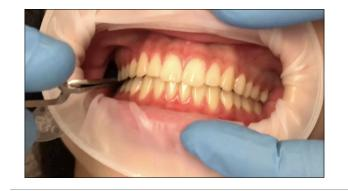

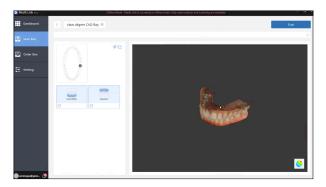

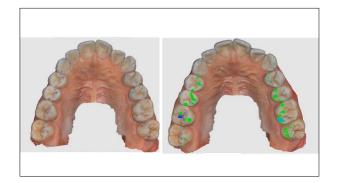

Buccal Bite

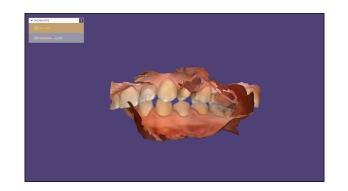

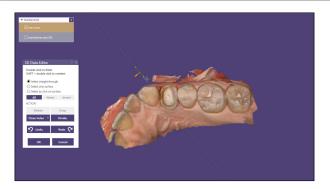

Imaging Tips

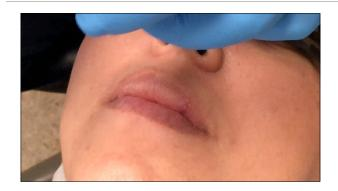

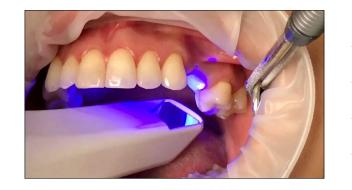

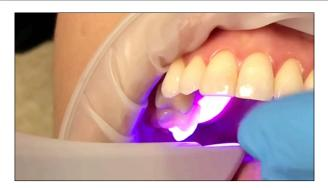

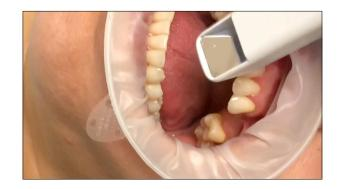

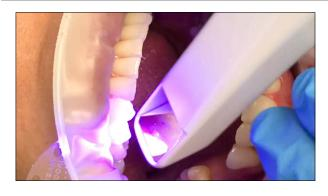

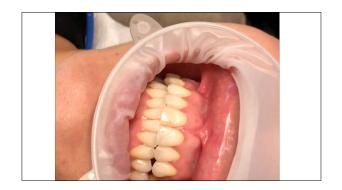



Relating Models to Each Other

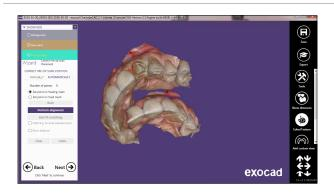

Merge CT and STL by Aligning Common points

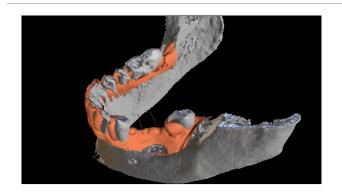

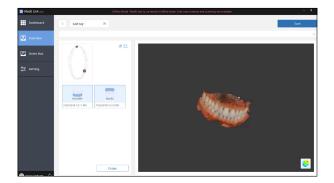

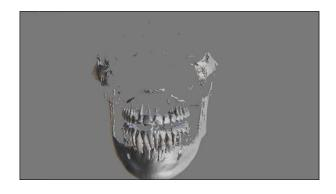







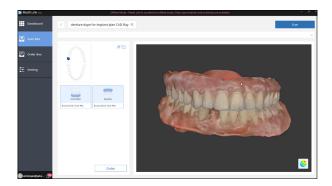

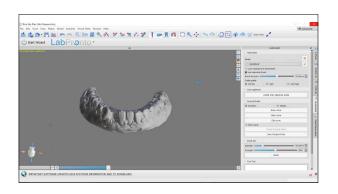

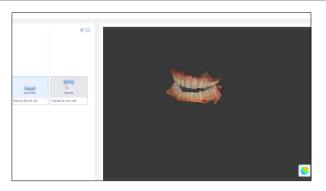

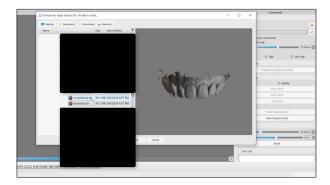

Full Mouth Rehab Simplified















































































































































